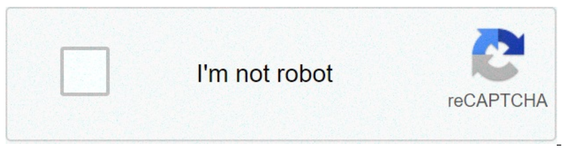

Continue

Normal left ventricular ejection fraction

Low normal left ventricular ejection fraction. Normal left ventricular ejection fraction at rest. Normal left ventricular ejection fraction by age. Normal left ventricular ejection fraction 60. Normal left ventricular ejection fraction echocardiography. What is considered normal left ventricular ejection fraction. Normal left ventricular ejection fraction uk. Normal left ventricular ejection fraction range.

Warning: Can only detect less than 5000 charactersÑ ... ðñ € ñ ñ ñ ñ ñ ñ ð ° ° ñ ñ ñ ñ ñ ð ð ð ð, ð ð ð ð ðñ,,, ,ððð ð ð ð ðµñ ¸ ´ ´ ´ ¤¤¤ ° ° ± † † †¸ ¸ ð ± ñ ñ ñ ñ ñ ð ð ð ð ± ± ñ ñ ñ ð ð ð ð ñ ñ ñ ñ ñ ñ ð ð ° Warning: Can only detect less than 5000 charactersÑ ÐµÑ Ð'ÐµÑ Ð½Ð¾Ð¼Ð¹ Ð½ÐµÐ'Ð¾Ñ Ñ Ñ Ð ° Ð¾Ñ Ð½Ð¾Ñ n d · Ð¿Ð¾Ð Ð¶Ð¿Ð² Ð²Ð¿Ð½ÐµÐ¸ Ð¿Ð¾Ð¿Ð¿Ð¿ÐµÑ Ð¼Ñ Ð¸Ð¼ Ð¸Ð¼Ñ Ð¸Ð¼Ñ Ð¸Ð¼Ñ